L'APPAREIL GENITAL FEMININ



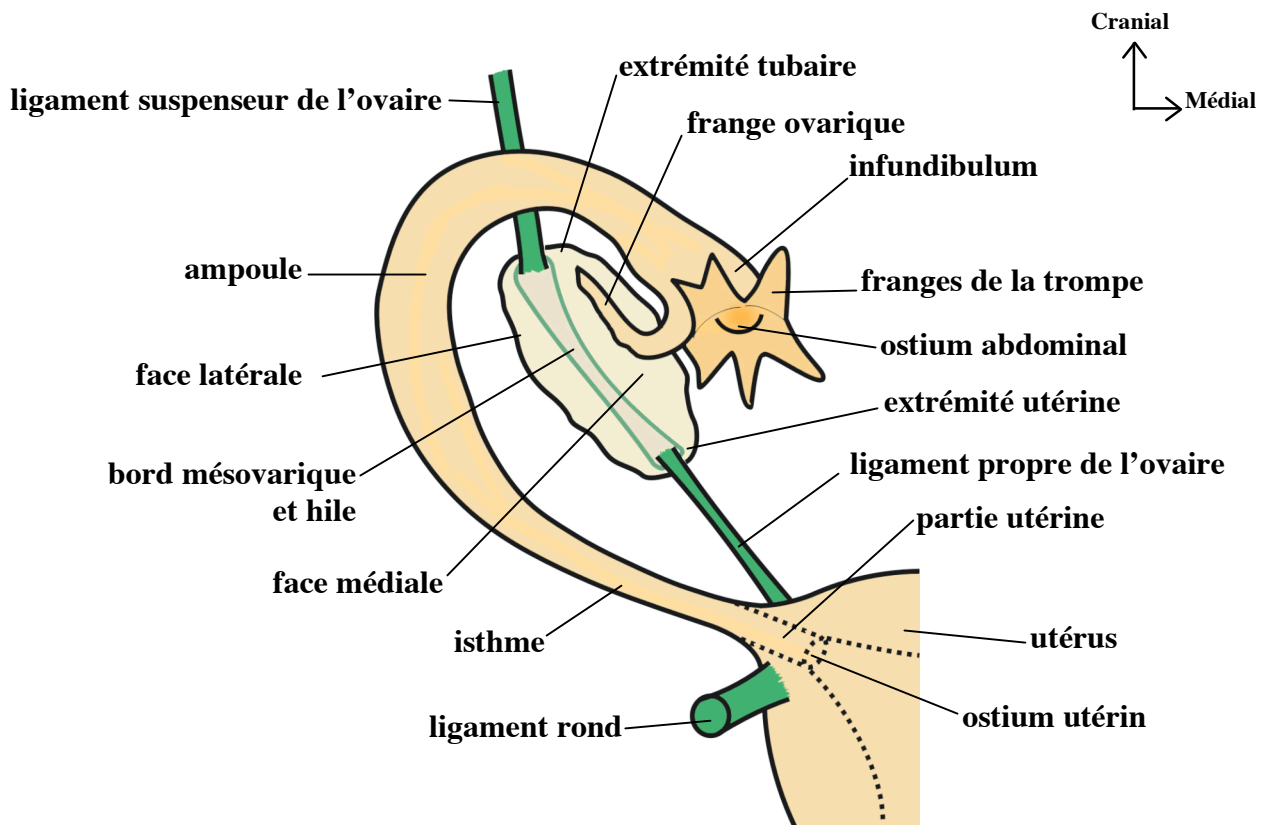

**Ovaire et trompe utérine
(vue ventrale)**

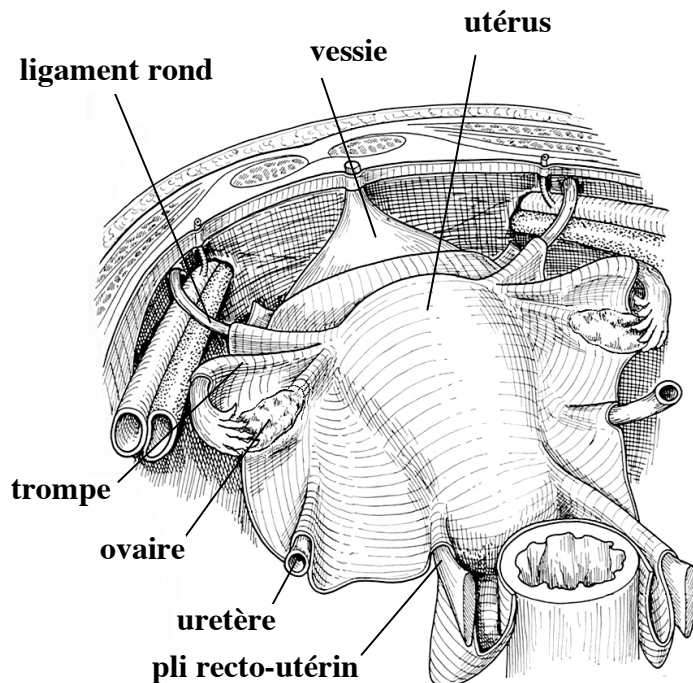

(vue latéro-dorsale gauche)

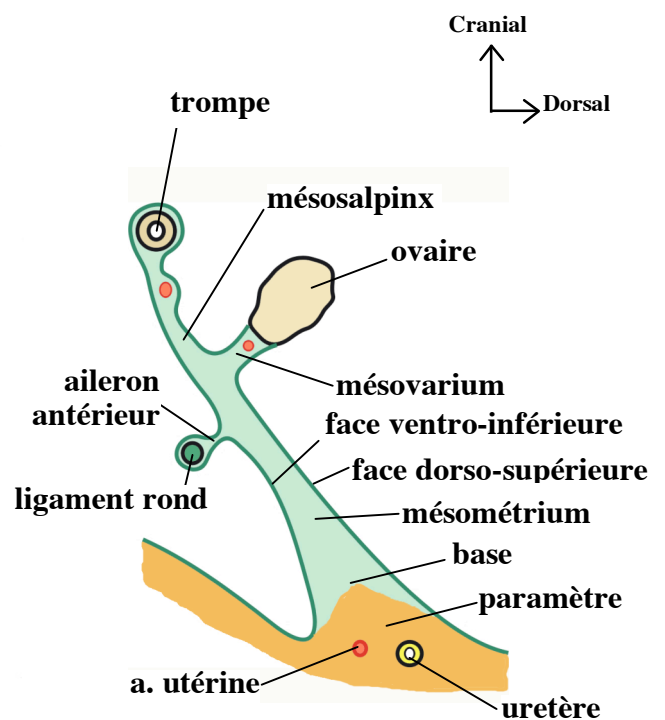

(coupe sagittale)

Les ligaments larges

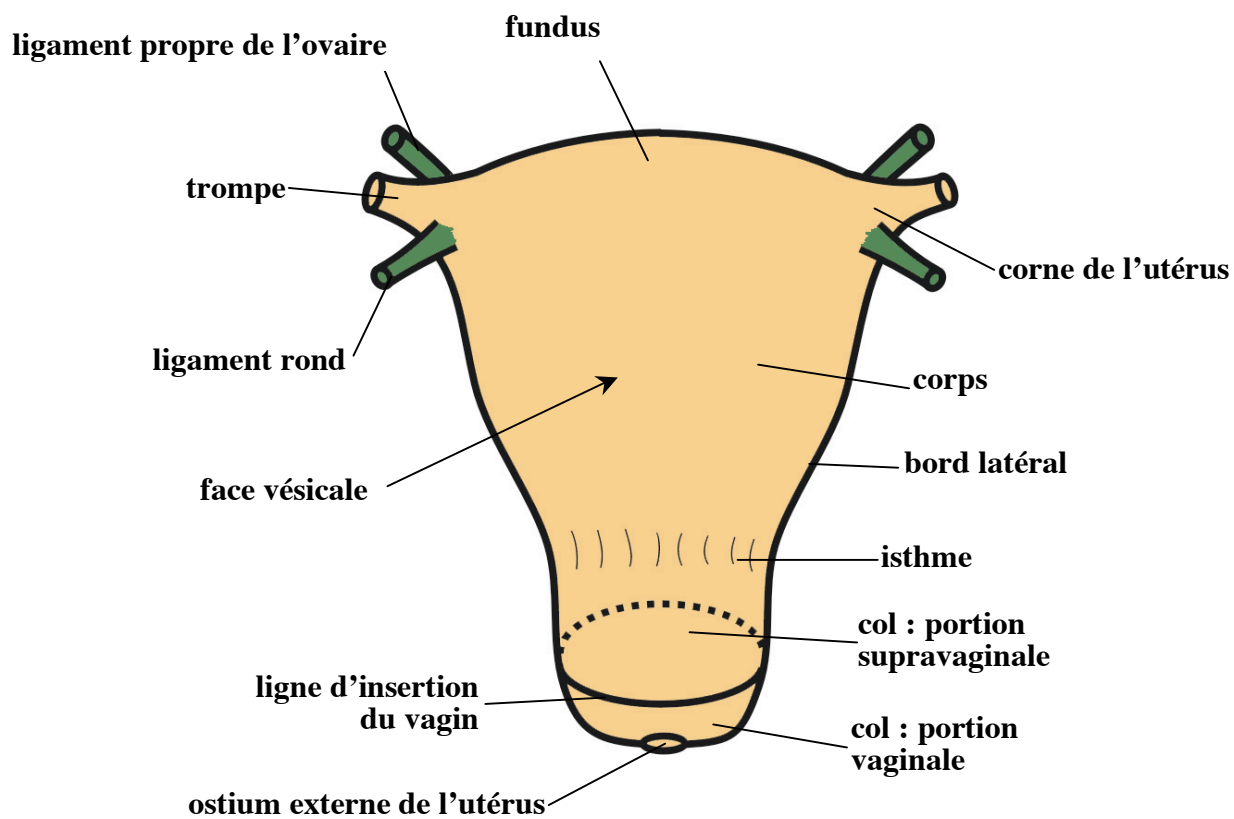

Vue ventrale

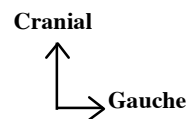

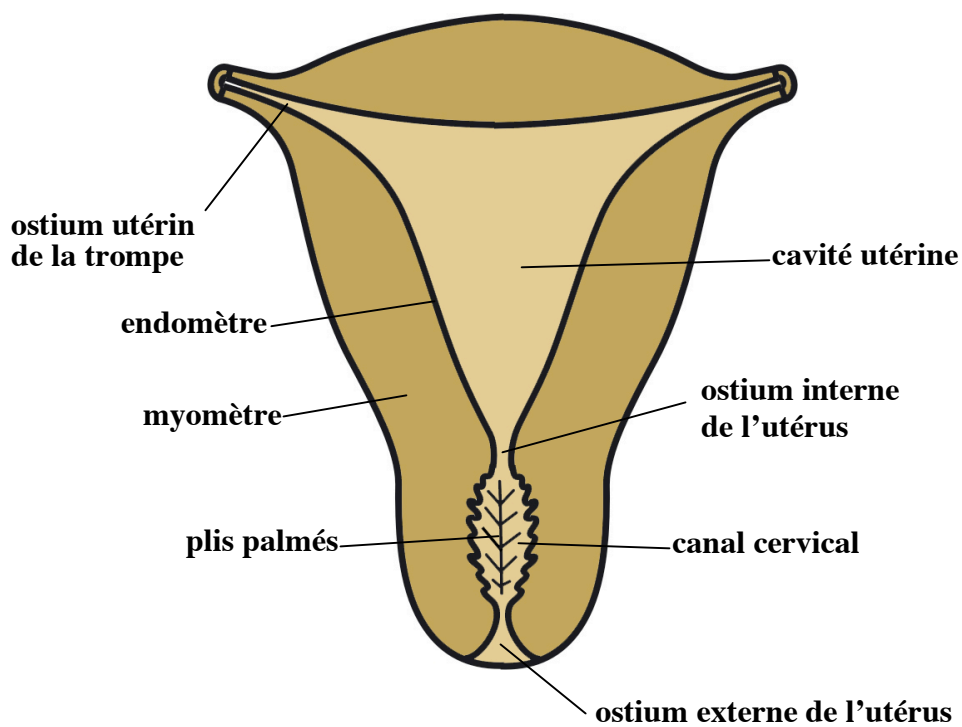

Coupe frontale

L'utérus



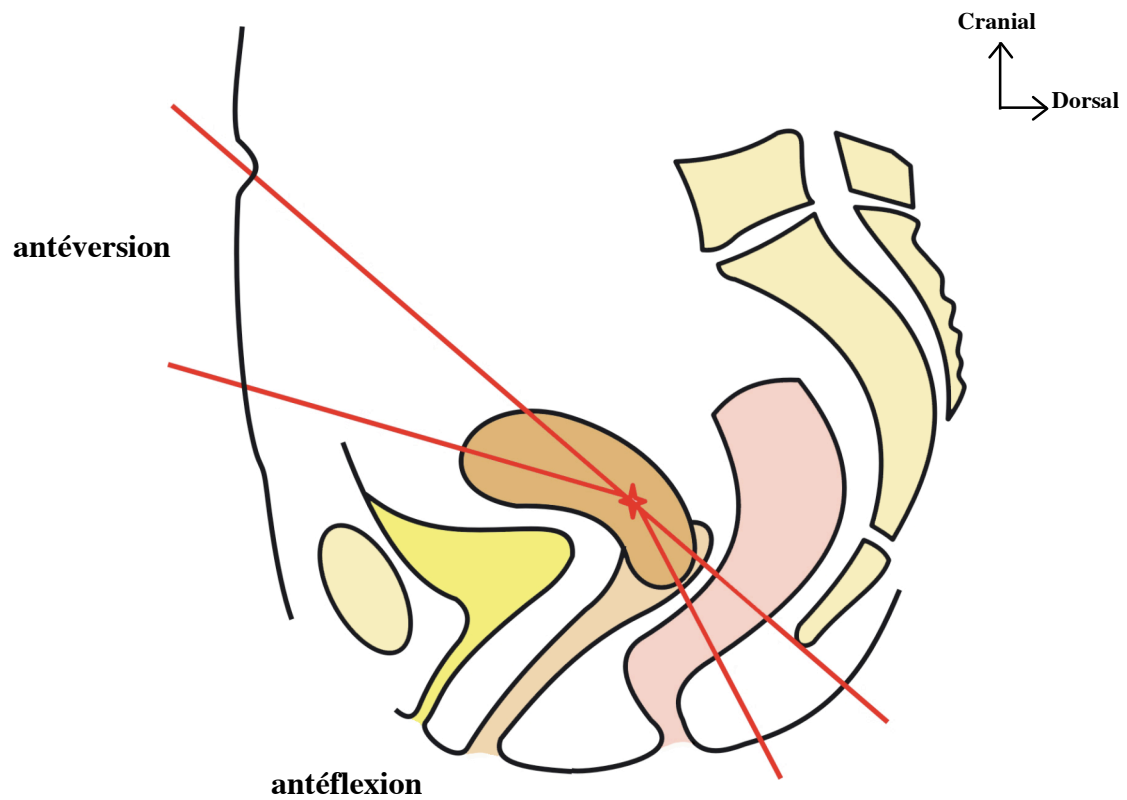

Direction de l'utérus



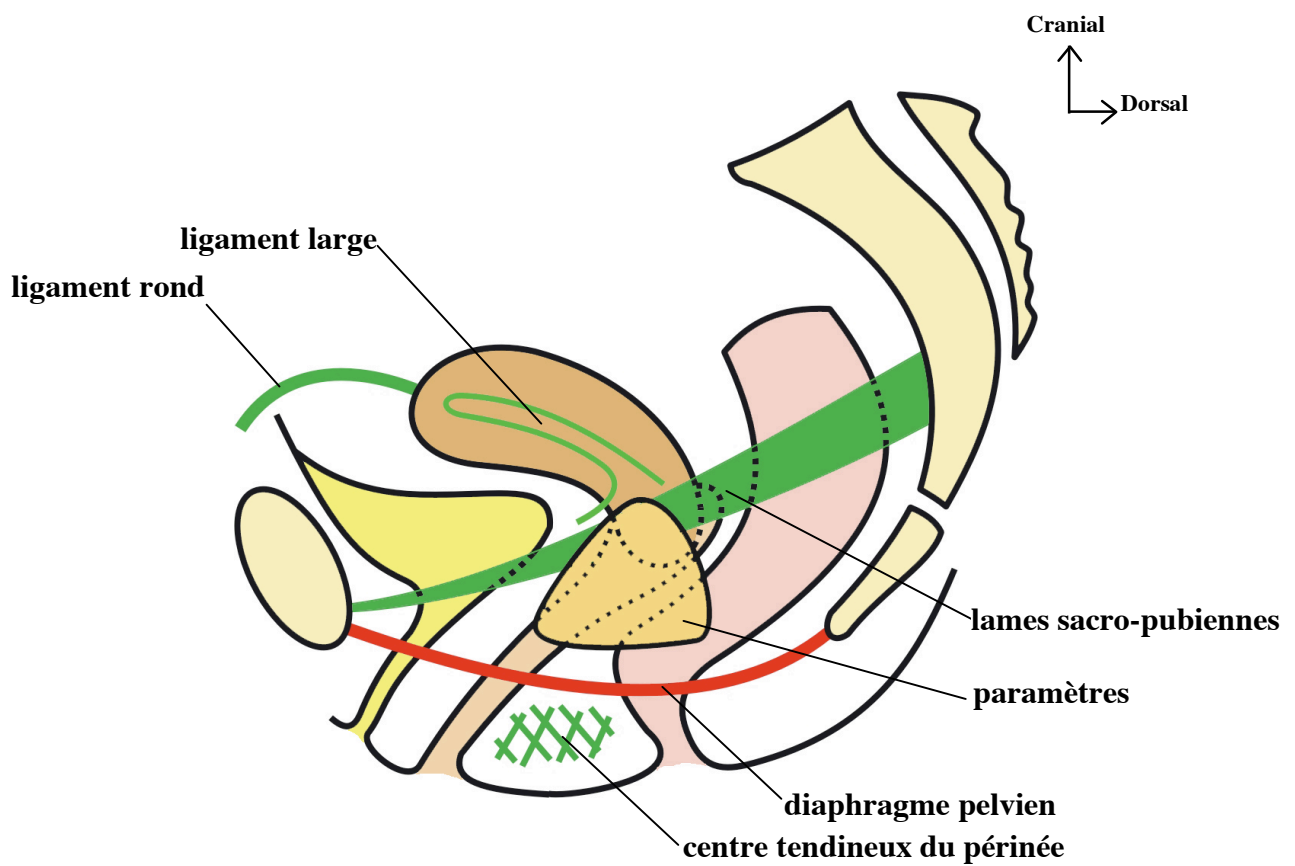

Moyens de fixité



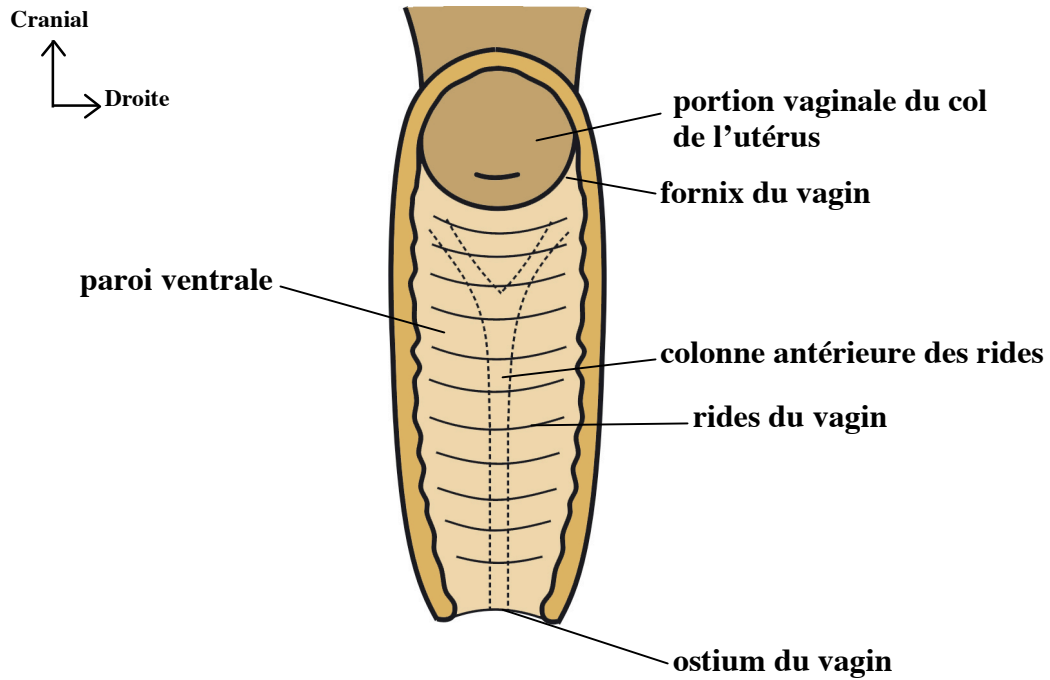

Le vagin
 (coupe frontale ; vue du segment ventral)



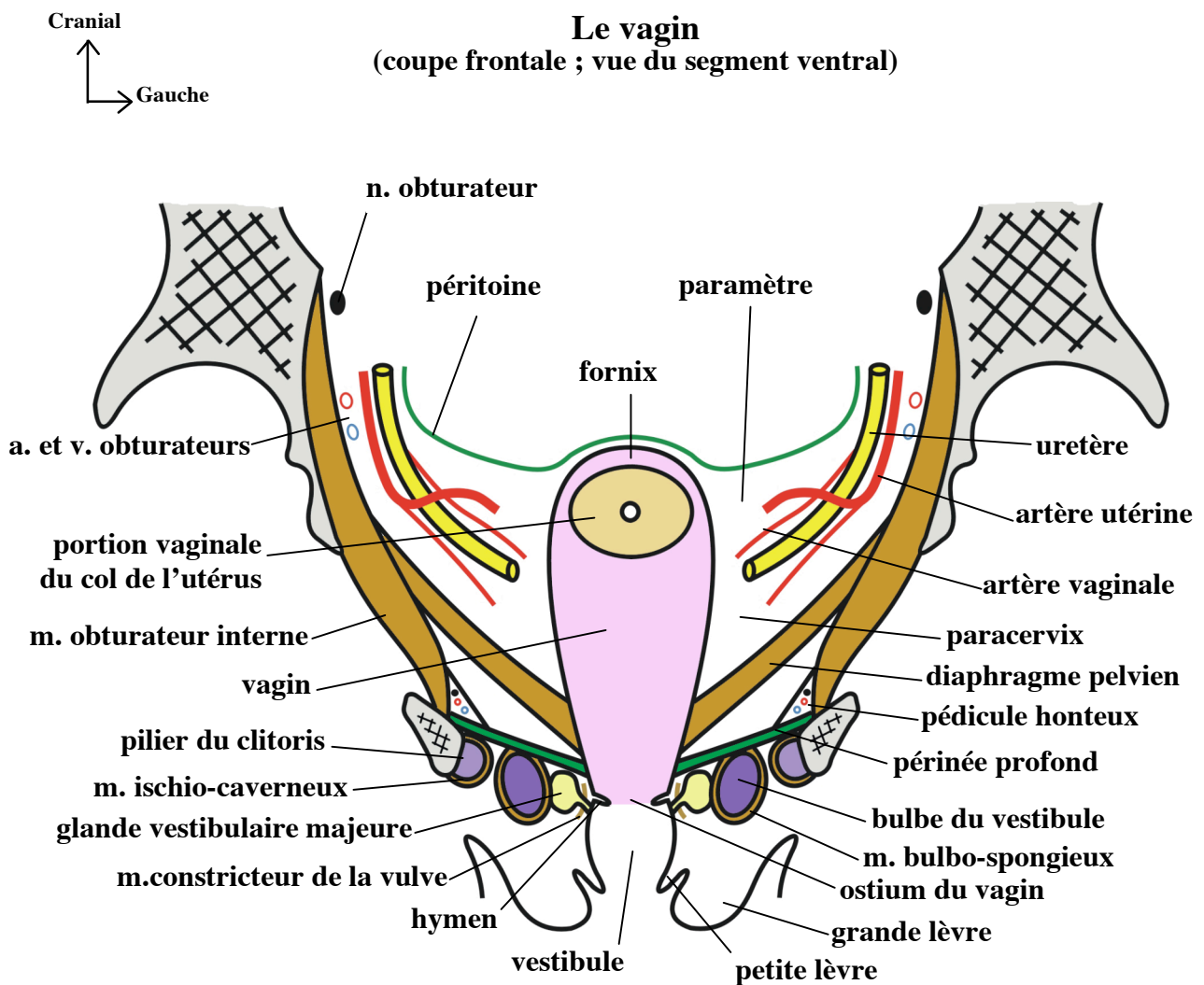

Coupe frontale du petit bassin passant par le vagin



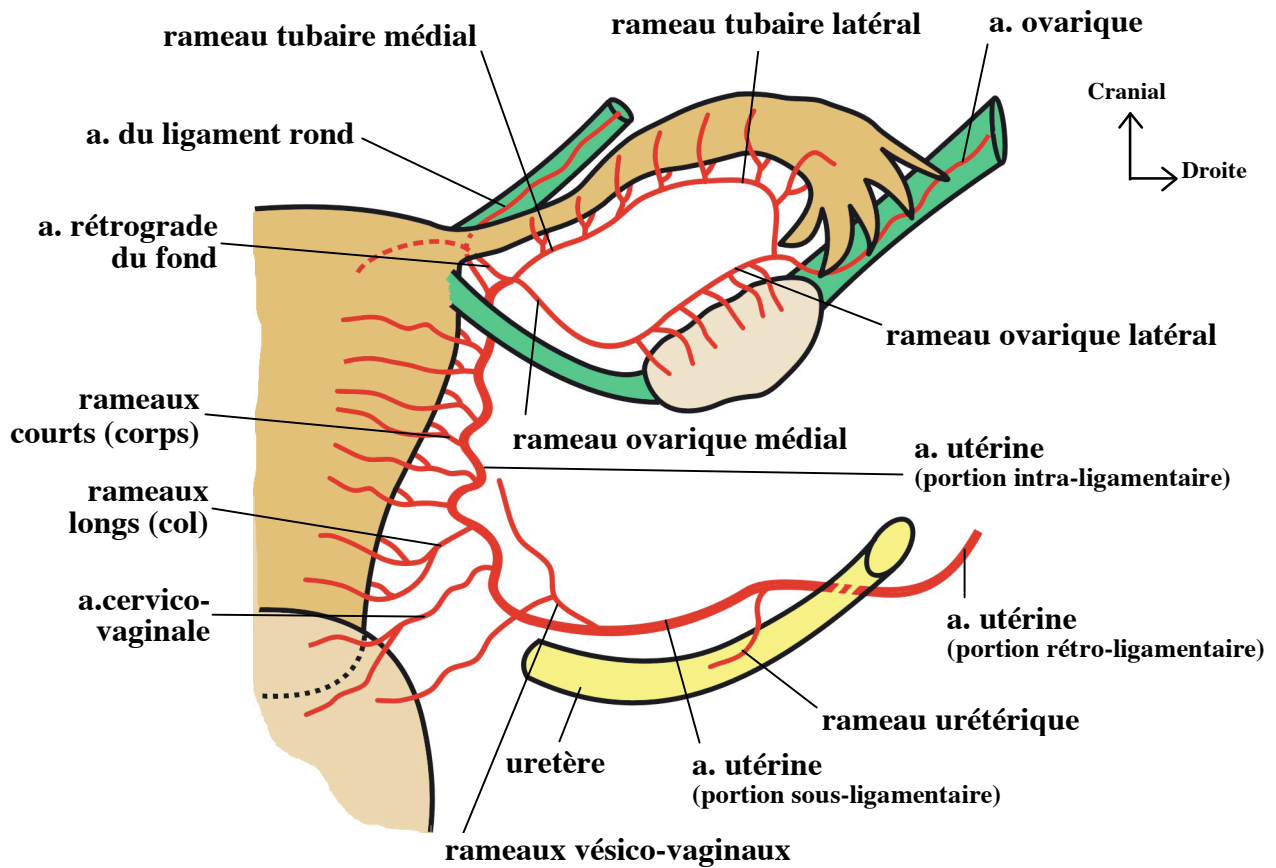

Vascularisation artérielle de l'appareil génital interne



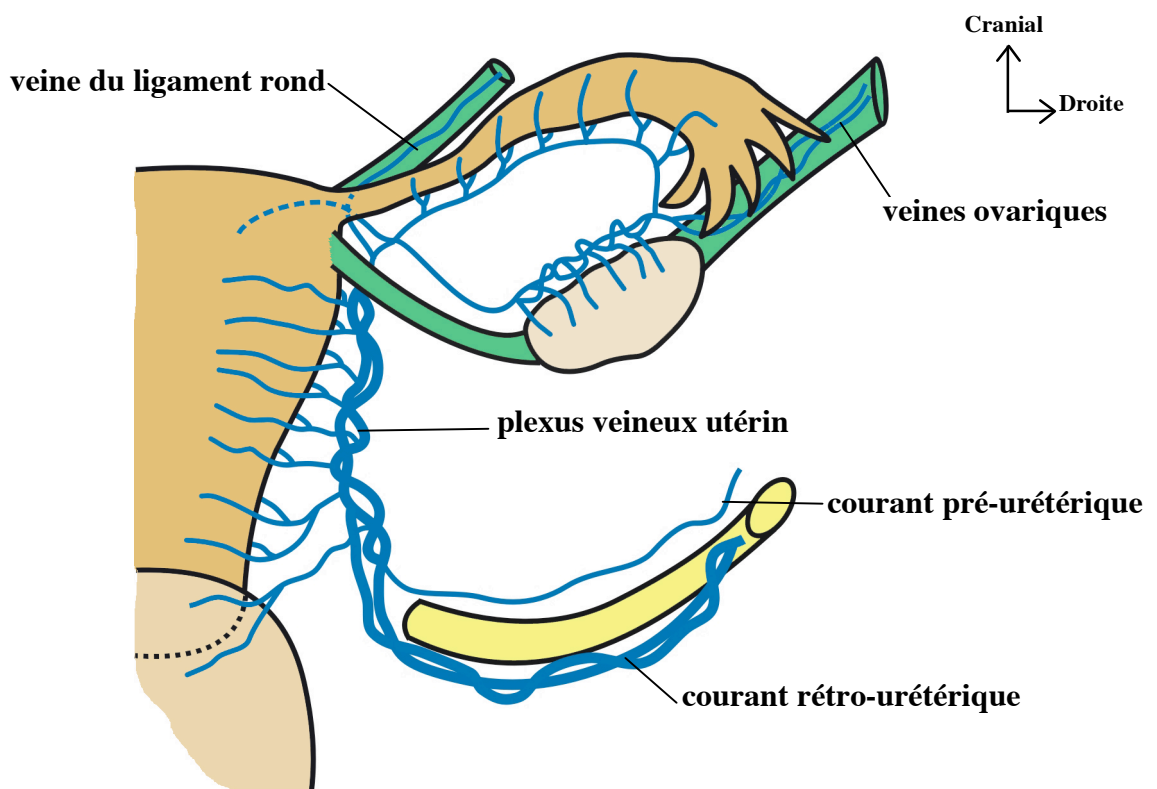

Vascularisation veineuse de l'appareil génital interne



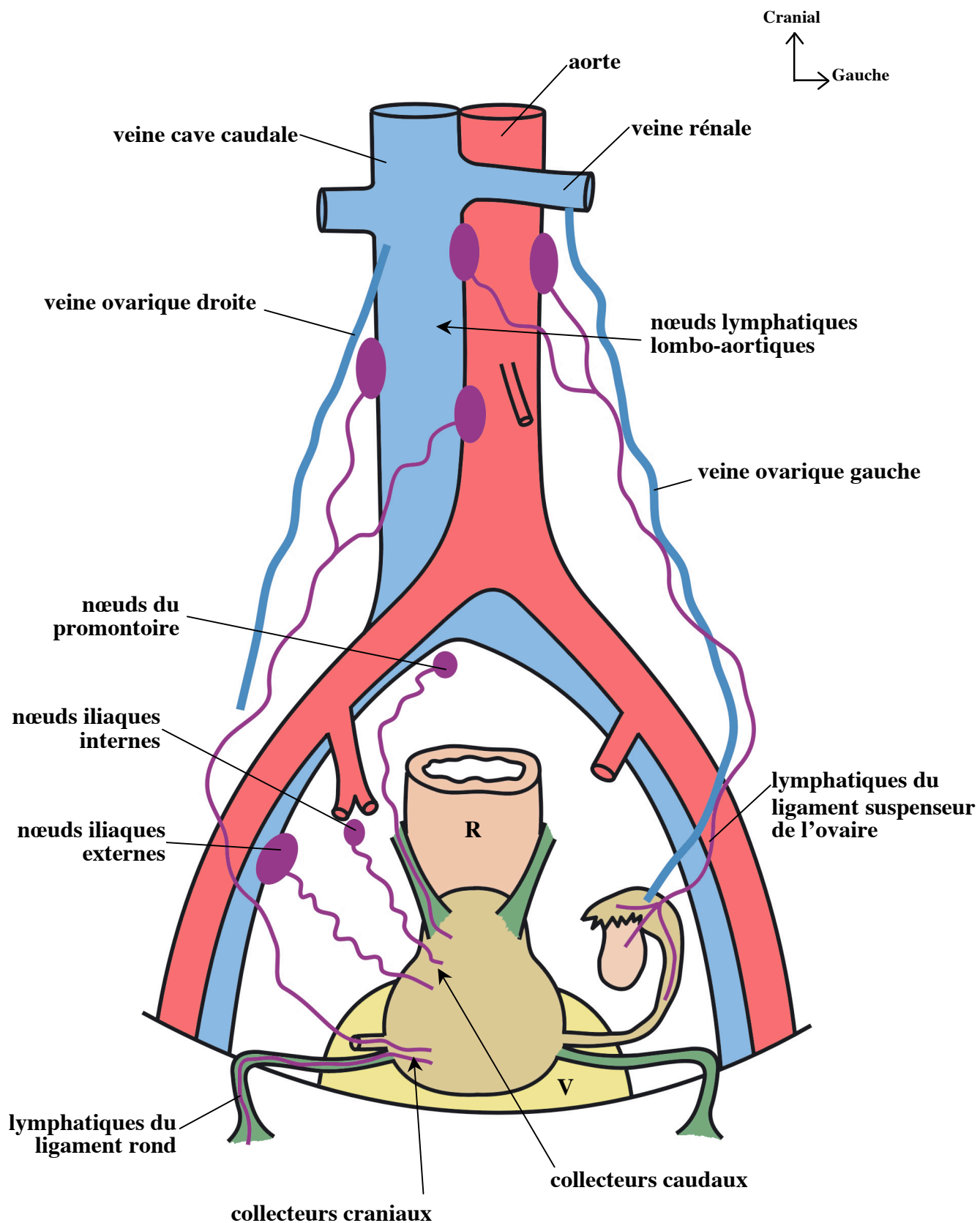

Vacularisation lymphatique de l'appareil génital interne
(vue ventrale des régions rétro-péritonéale et pelvienne)



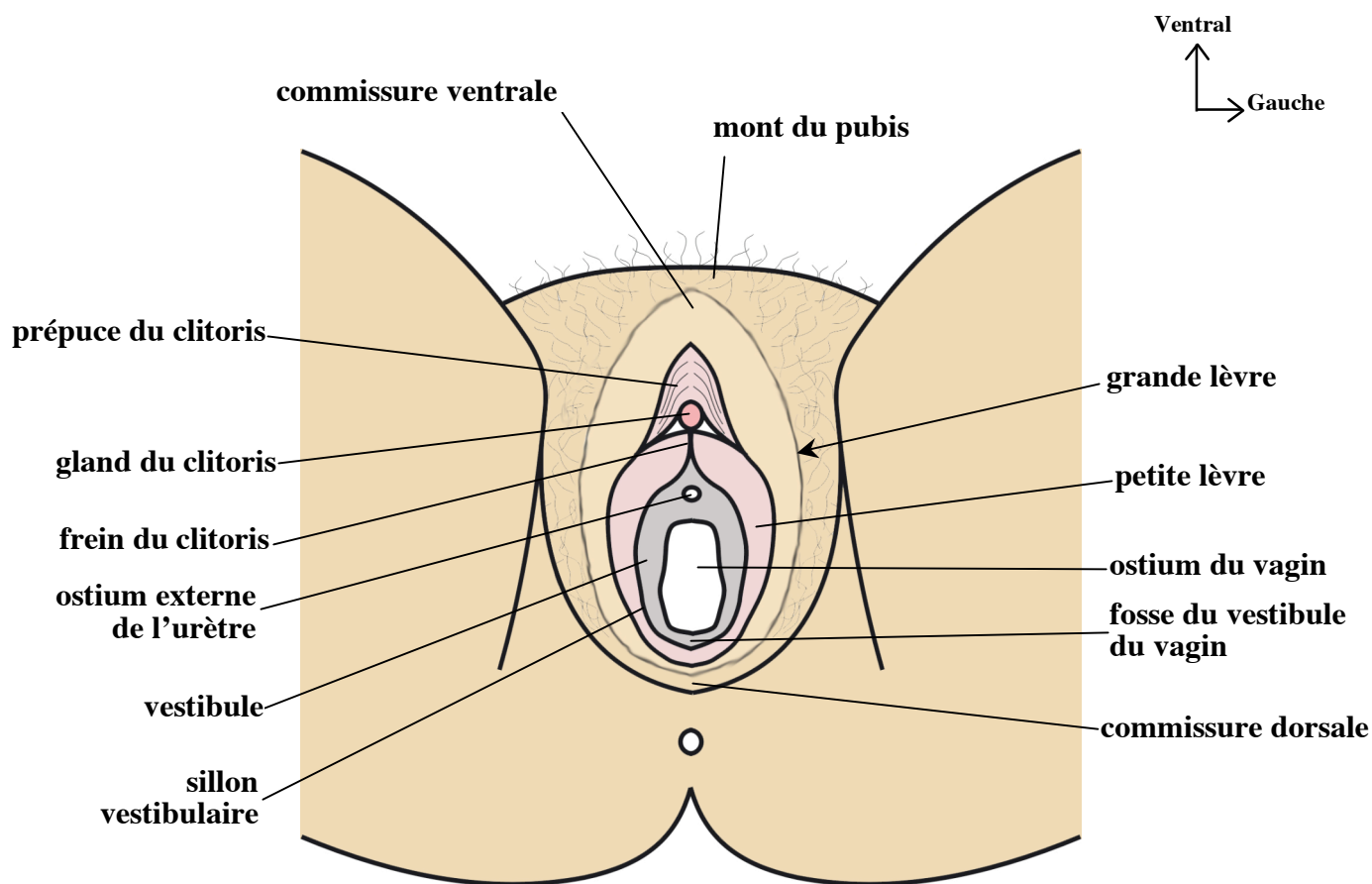

La vulve (position gynécologique)



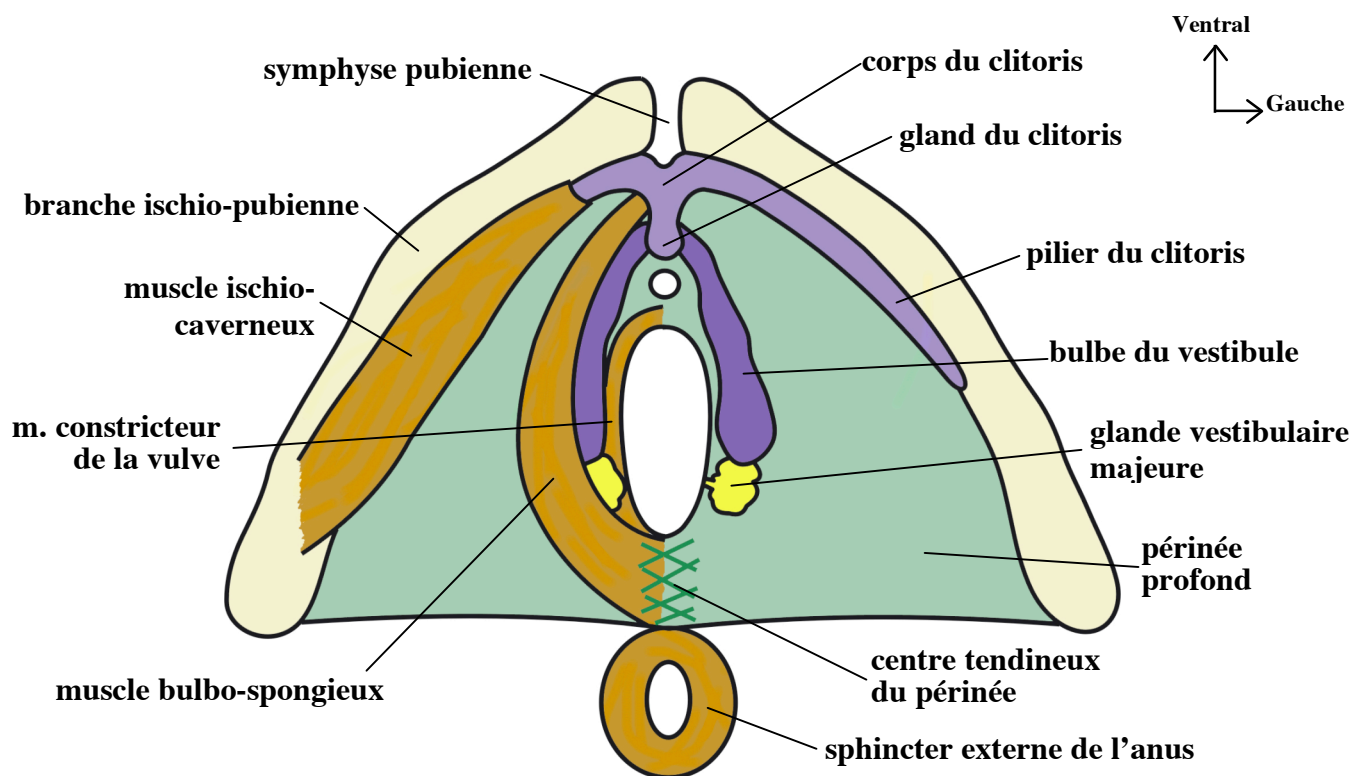

Vue inférieure du périnée