La corne ventrale. Les colonnes motrices



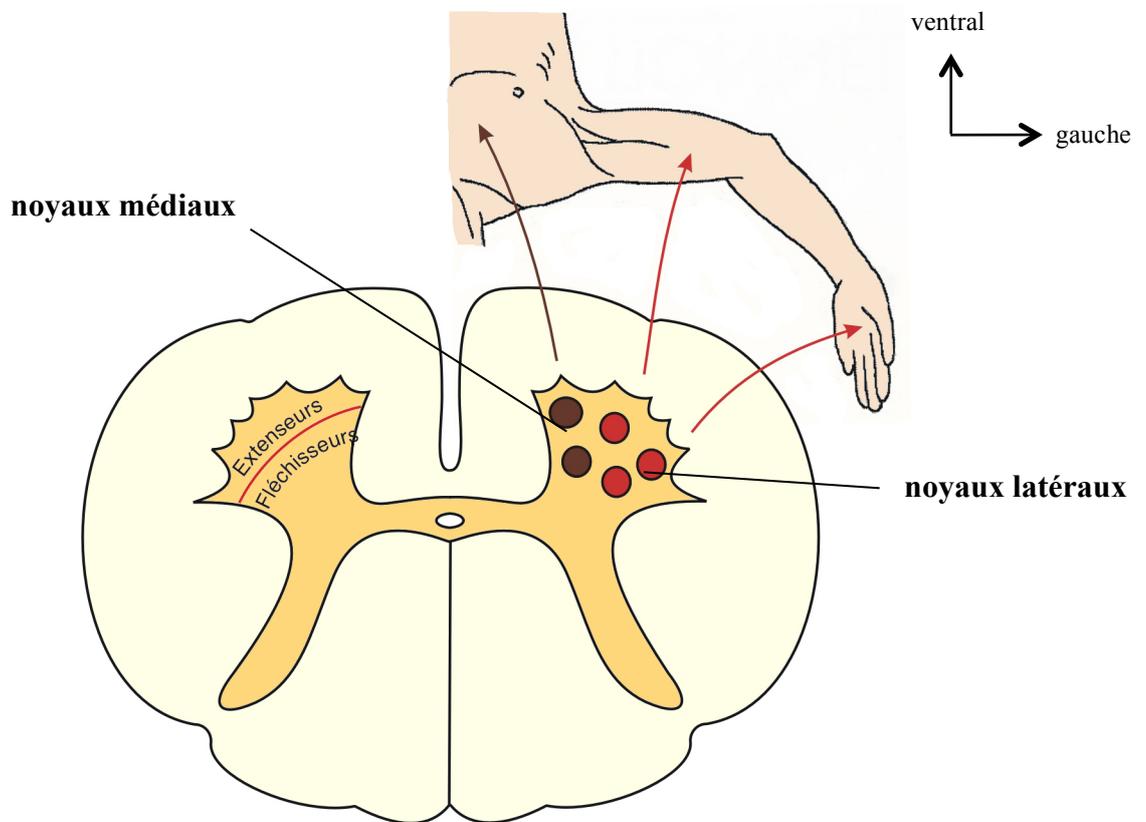

Somatotopie des noyaux de la corne ventrale



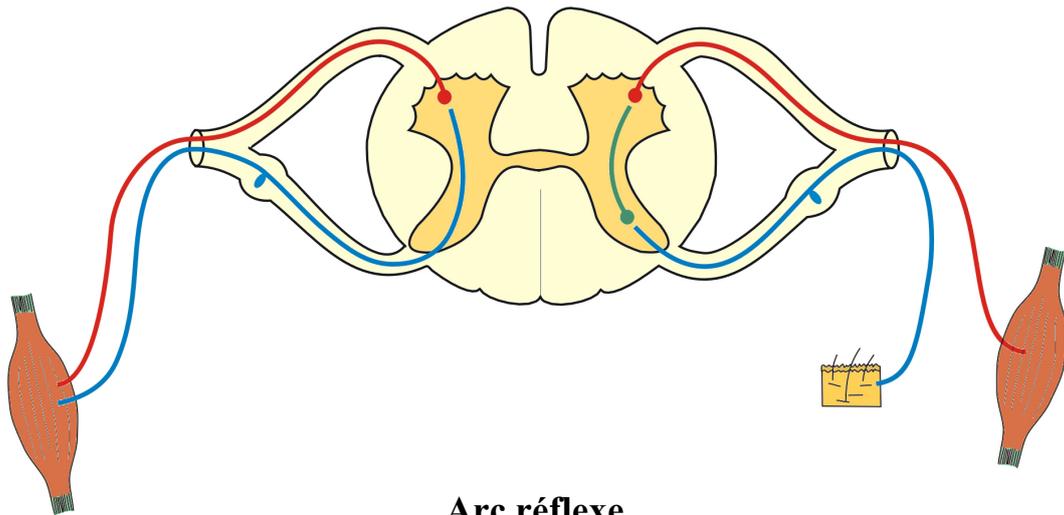

Arc réflexe
 (réflexe proprioceptif à gauche et extéroceptif à droite)



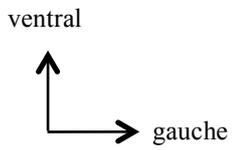

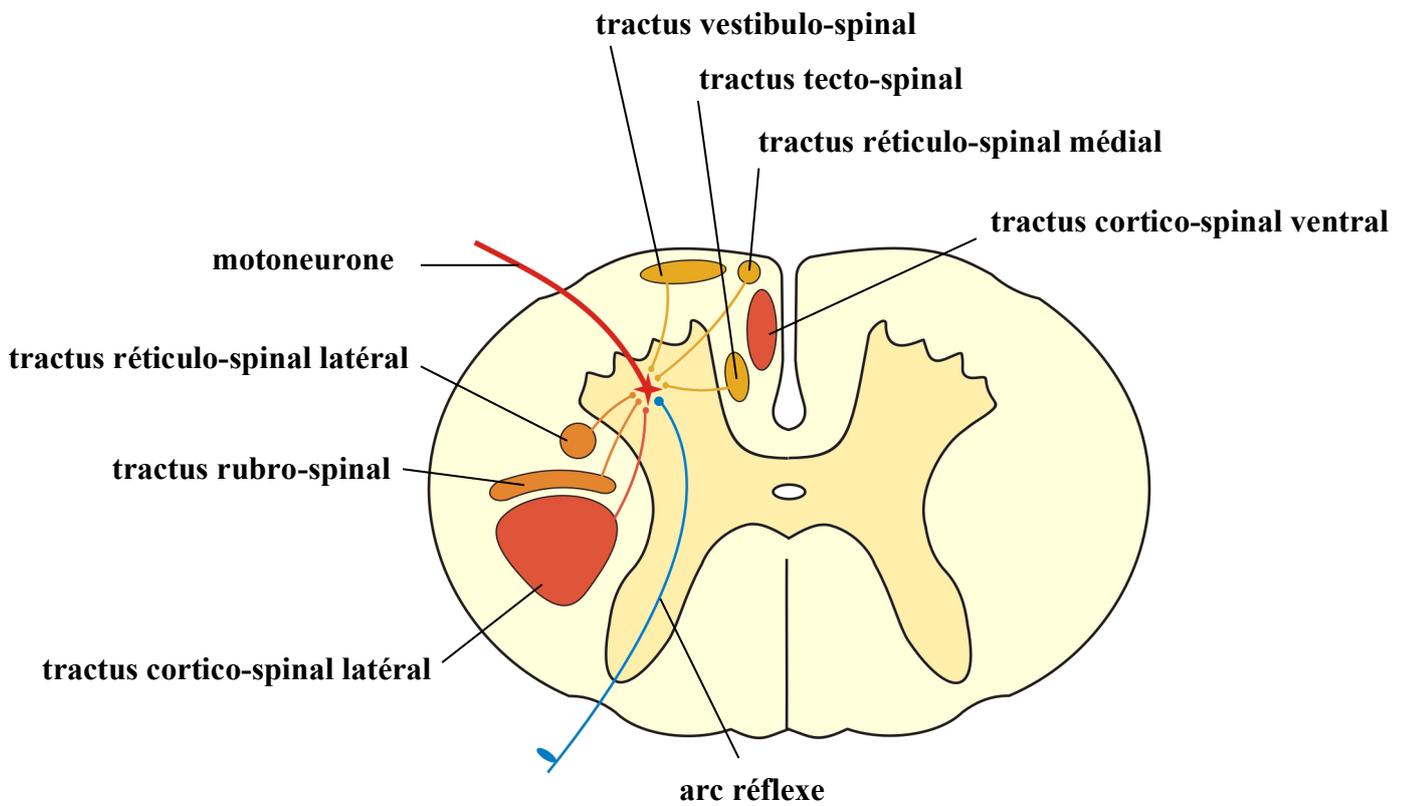

La voie finale commune



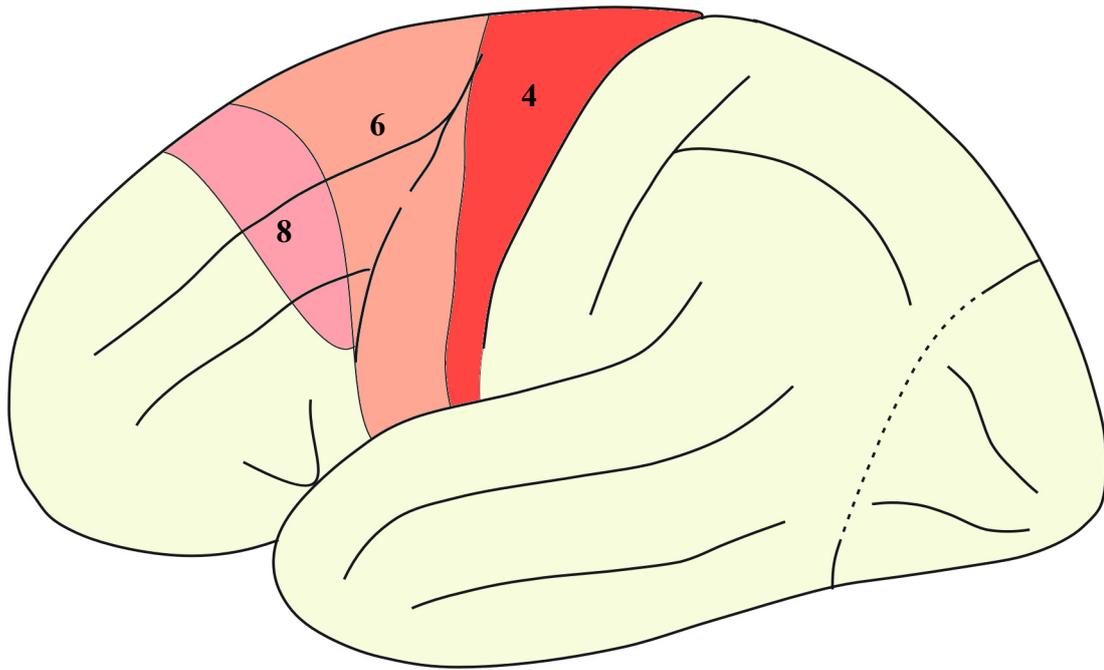

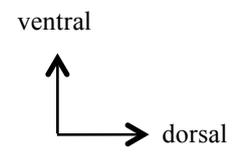

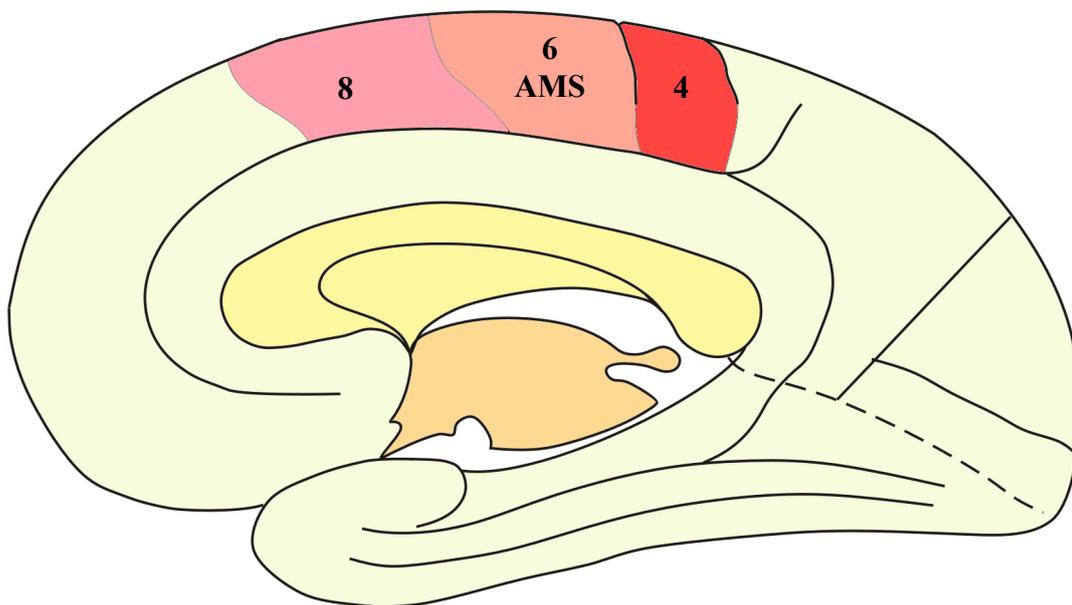

Le cortex moteur et le cortex premoteur



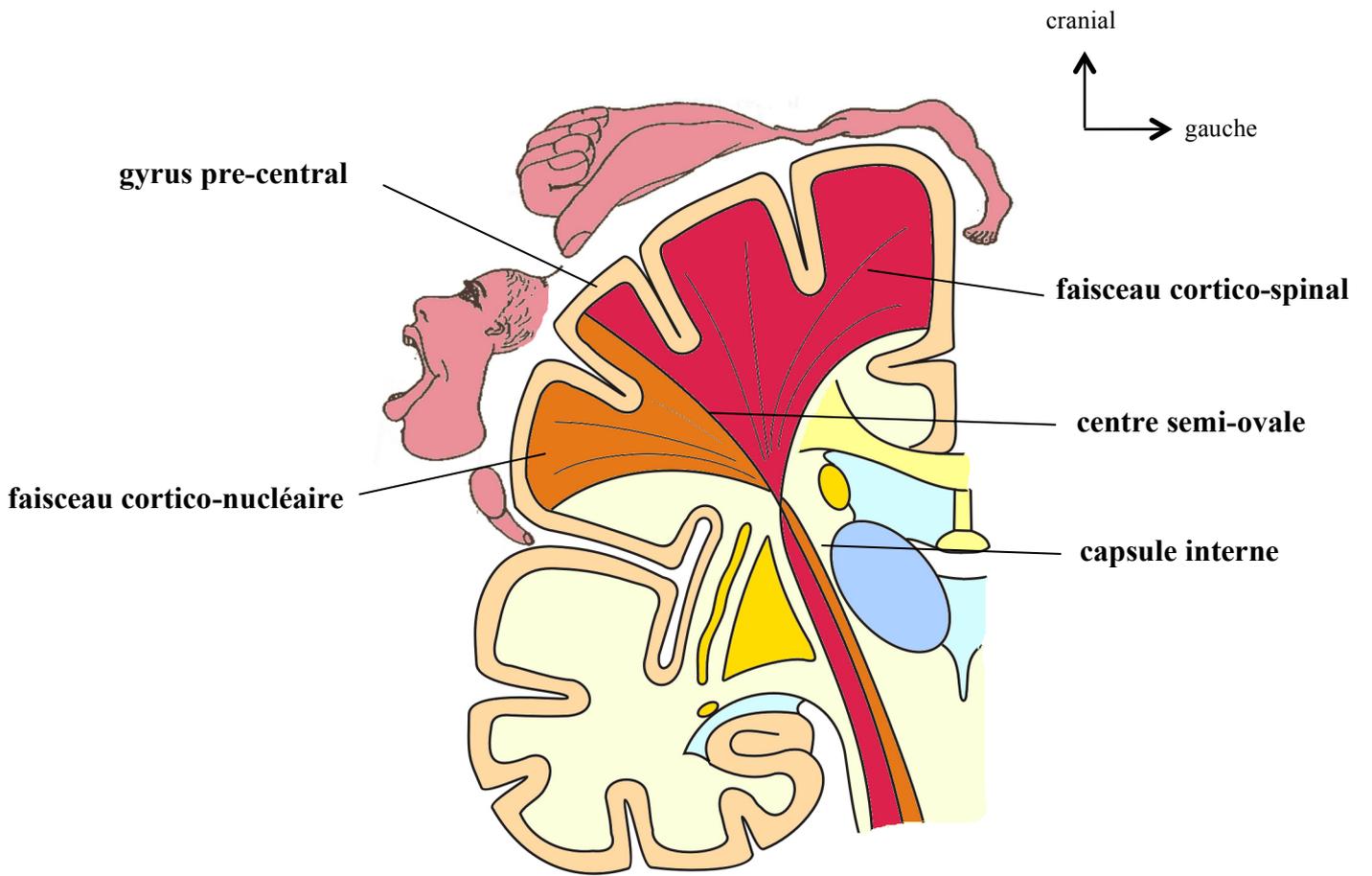

Le tractus pyramidal



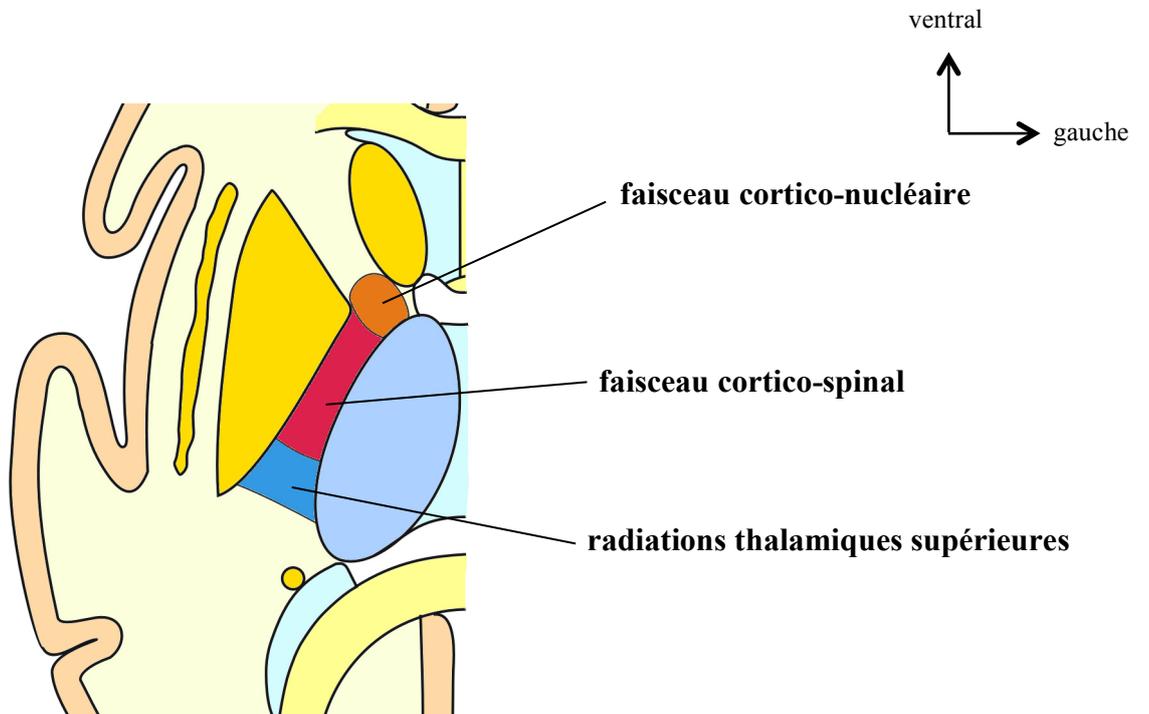

Voies motrices et sensibles dans la capsule interne



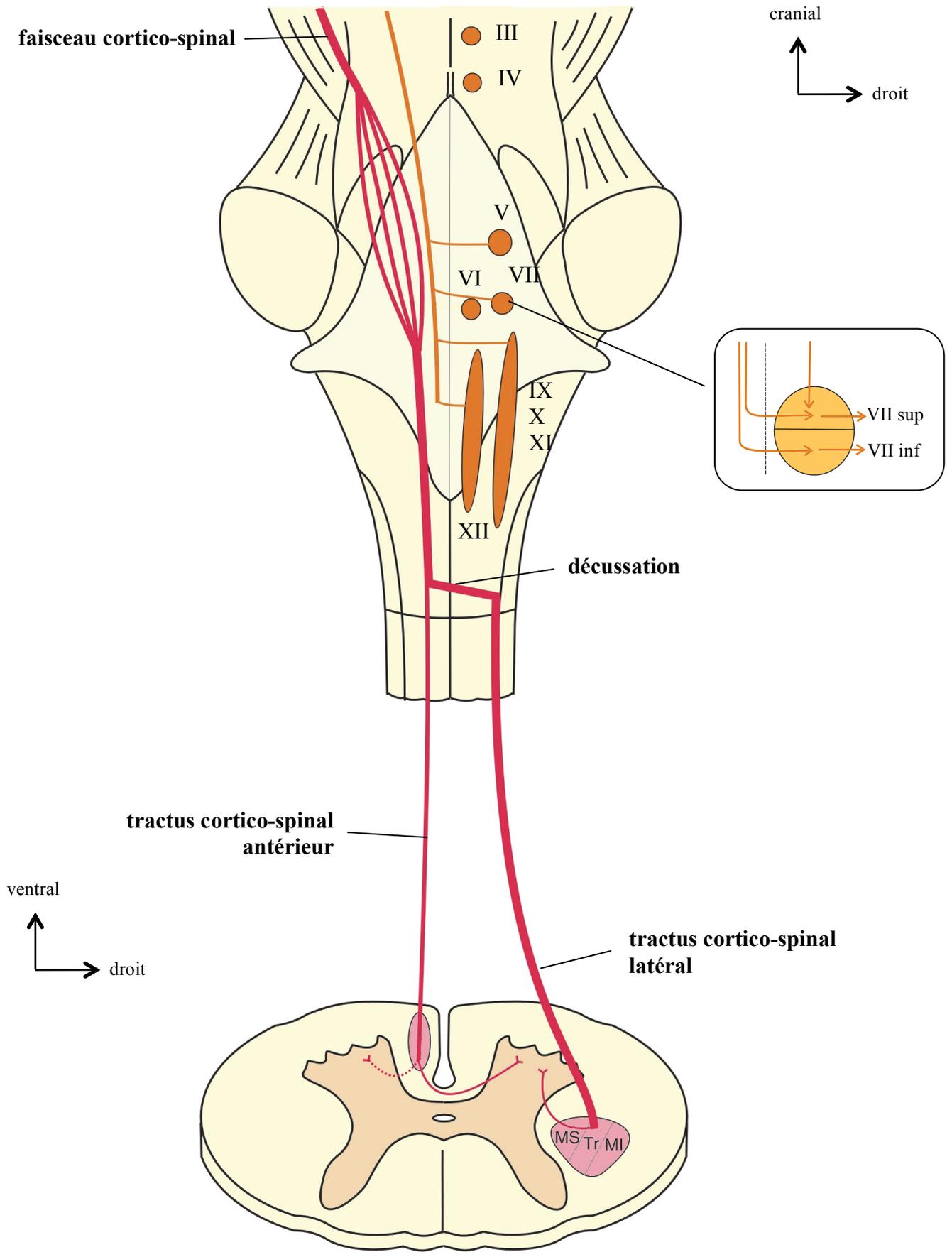

Le tractus pyramidal



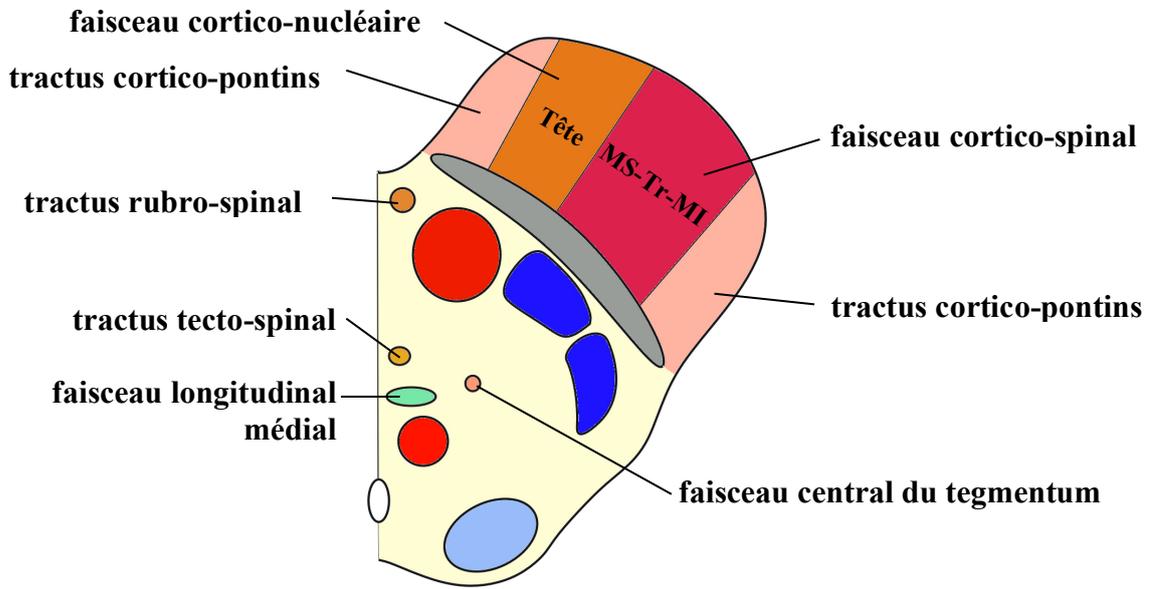

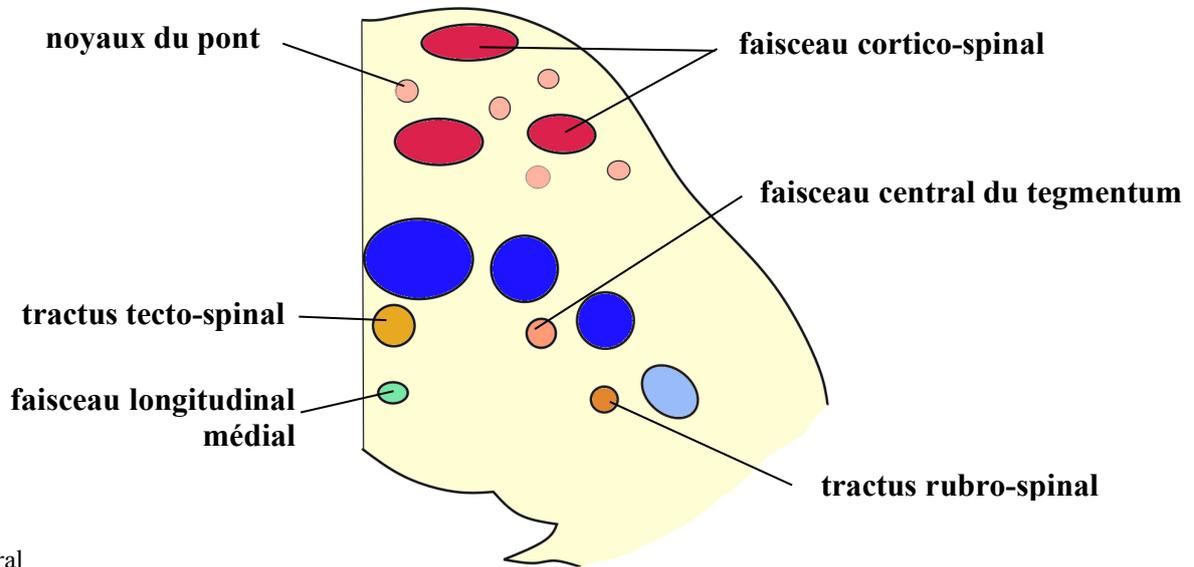

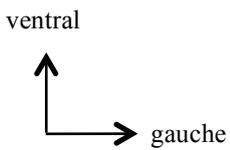

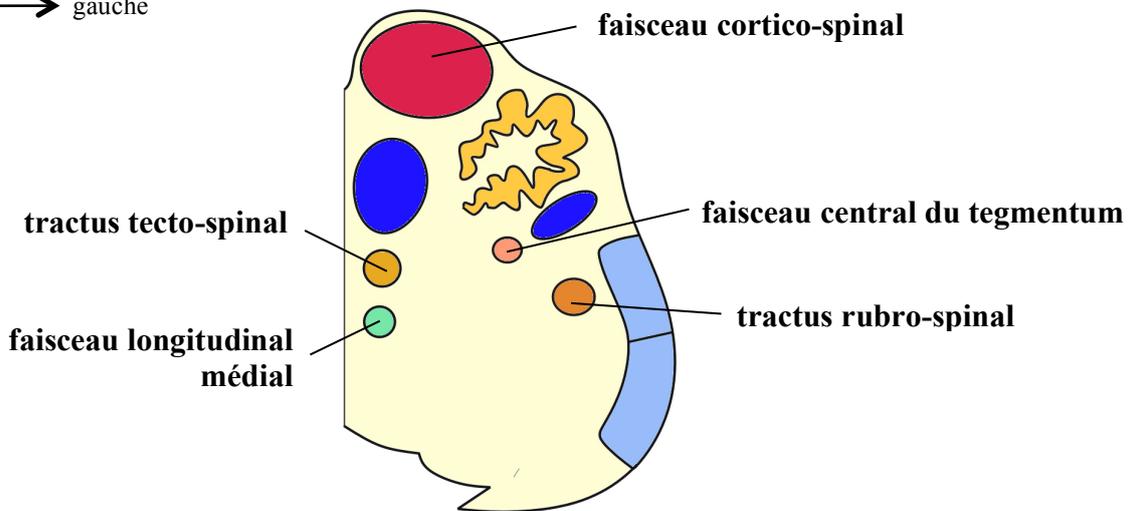

Coupes du tronc cérébral et formations motrices

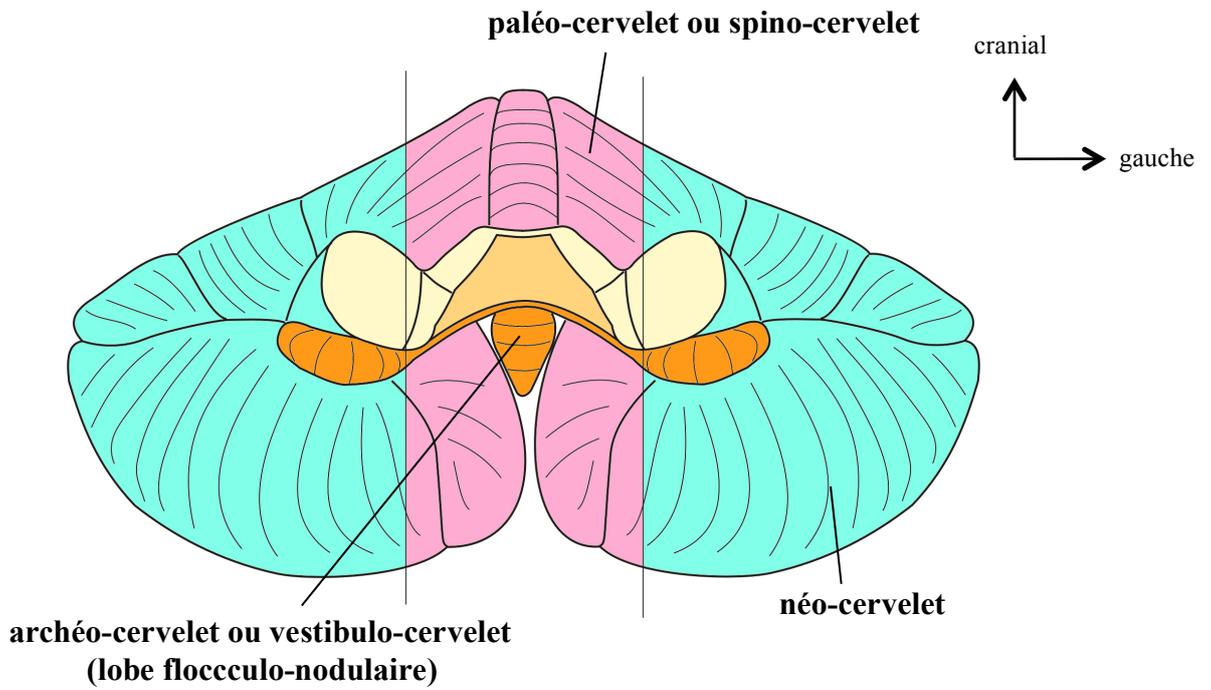

Division fonctionnelle du cervelet (vue ventrale)



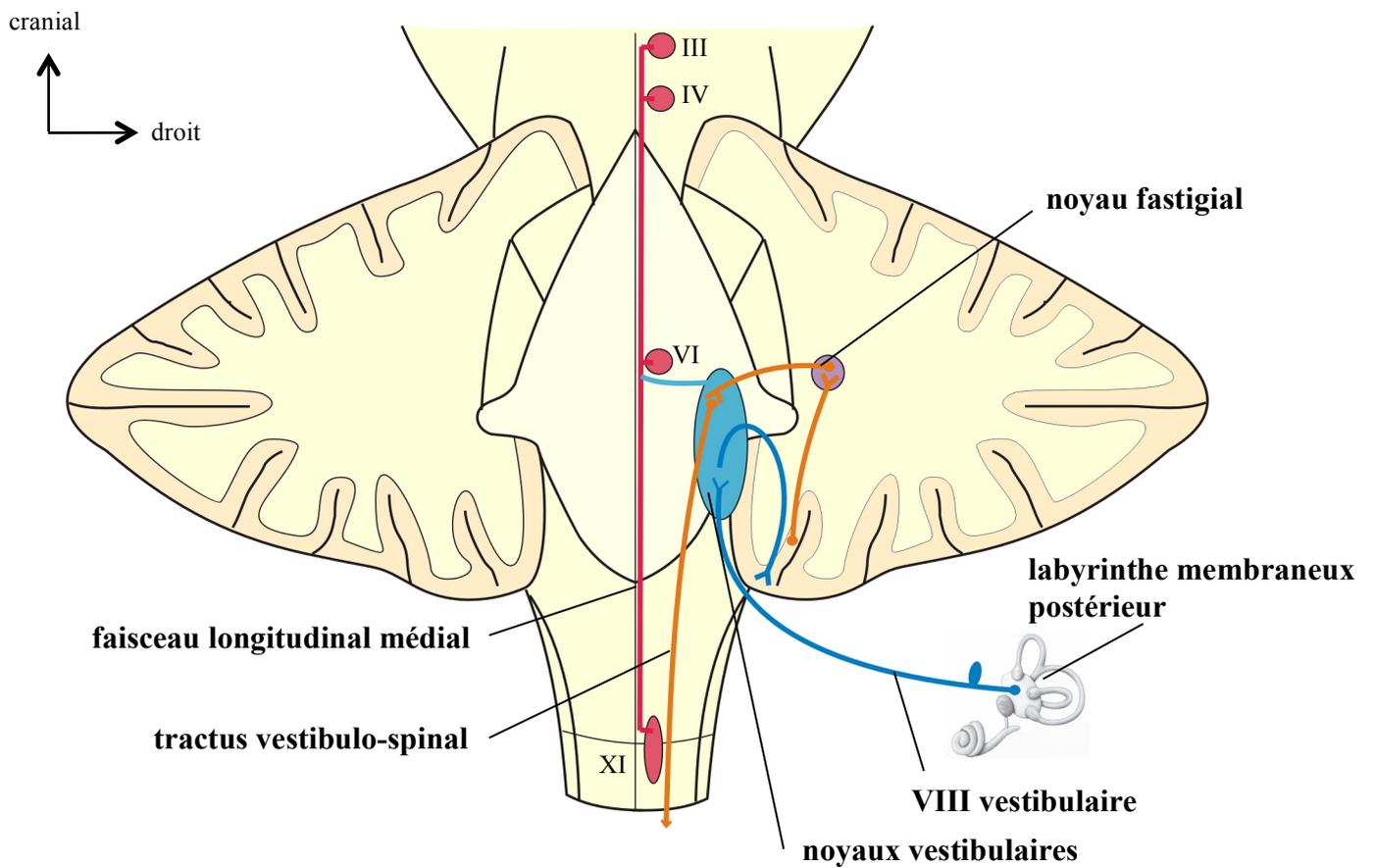

L'archéo-cervelet (lobe flocculo-nodulaire)

cranial
↑
droit
→

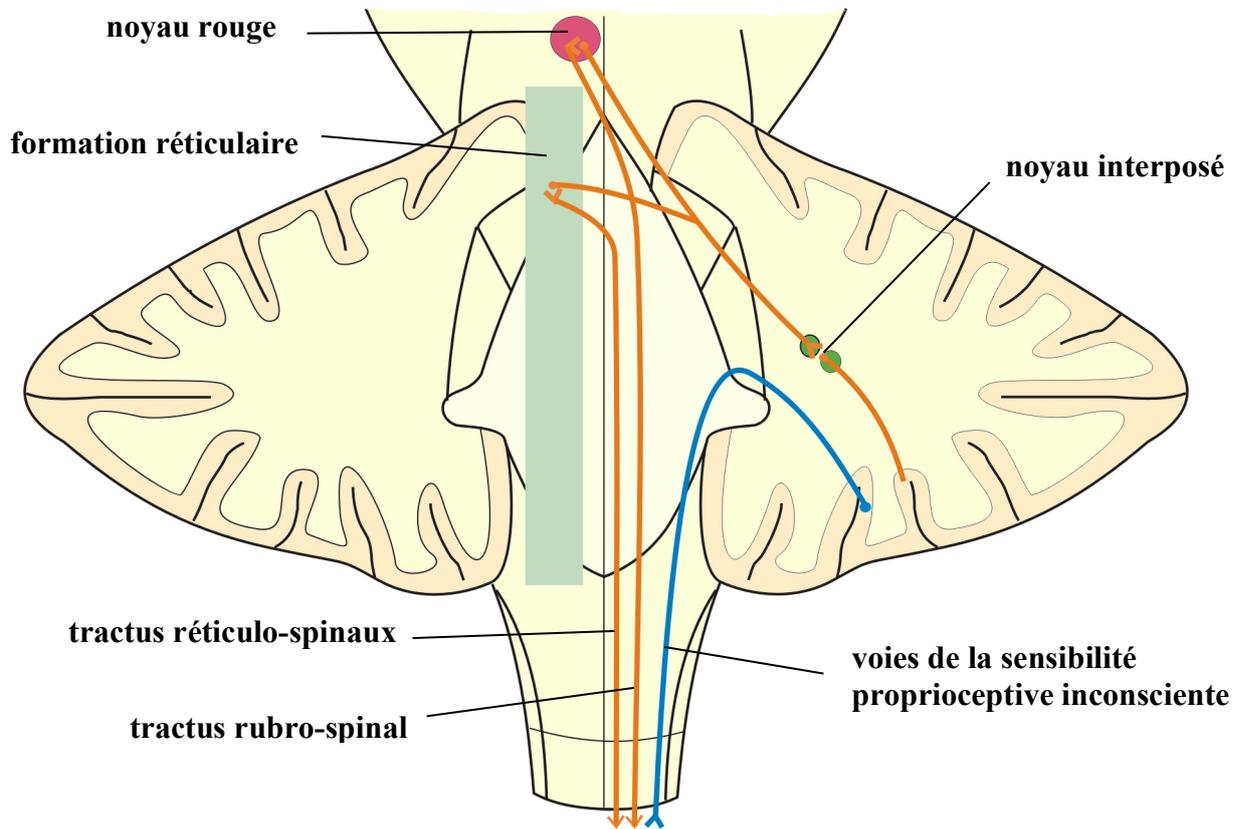

Le paléo-cervelet

cranial
↑
droit
→



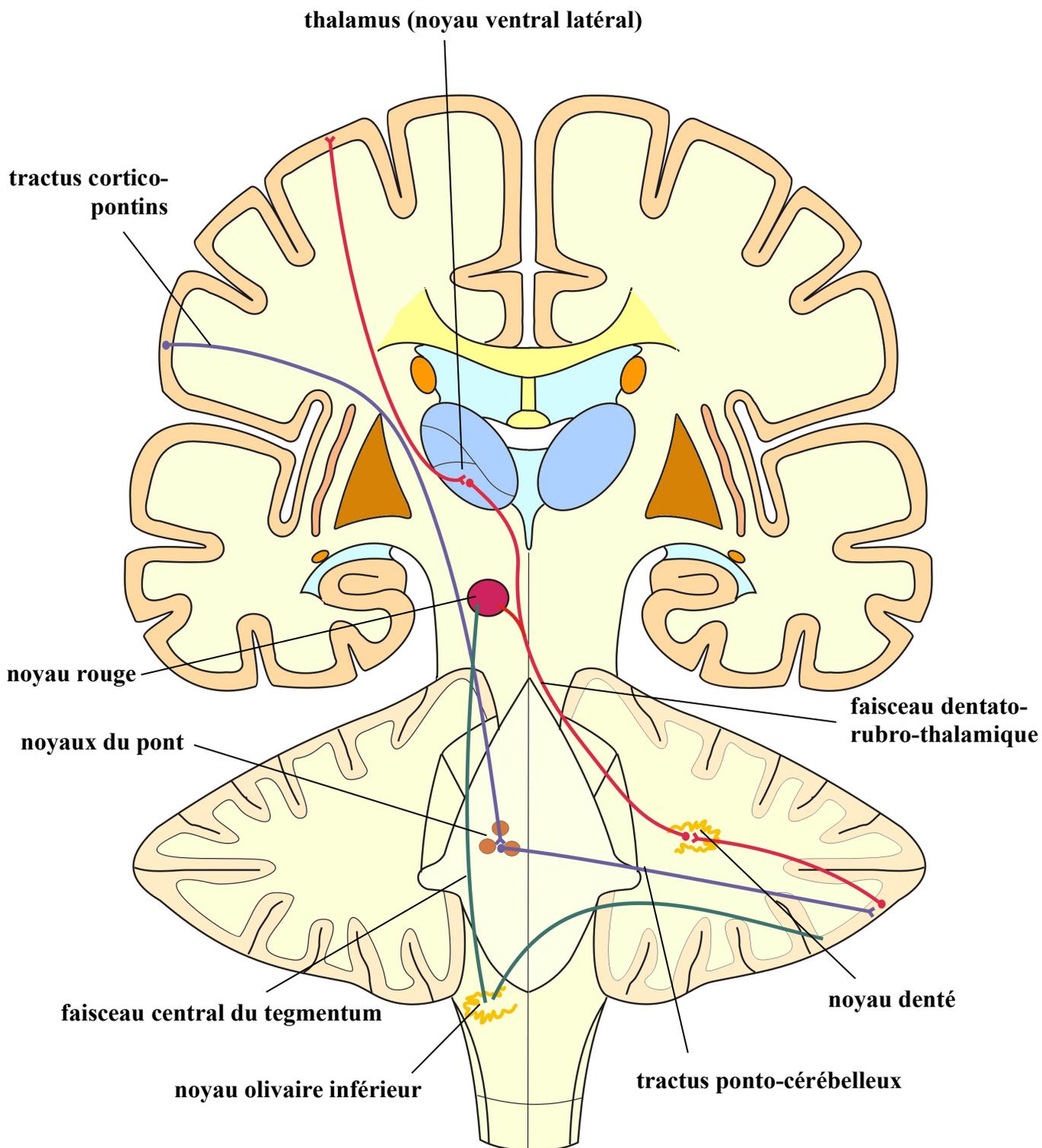

Le néo-cervelet





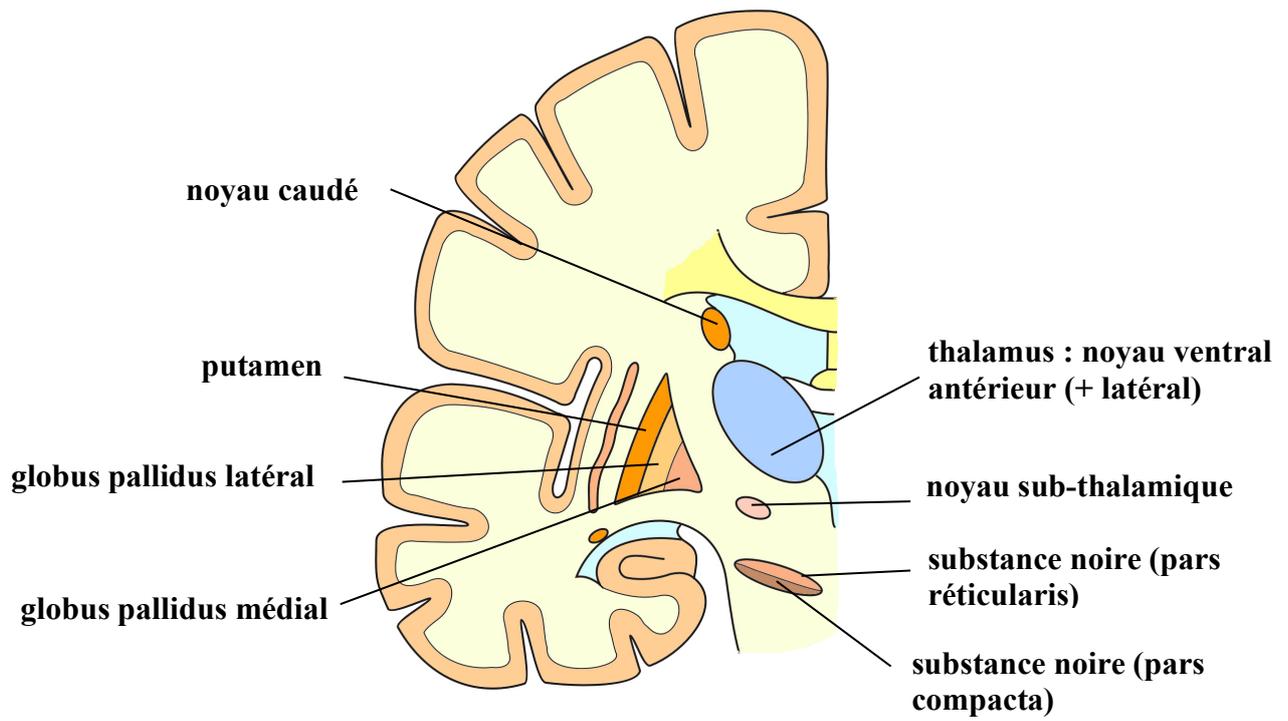

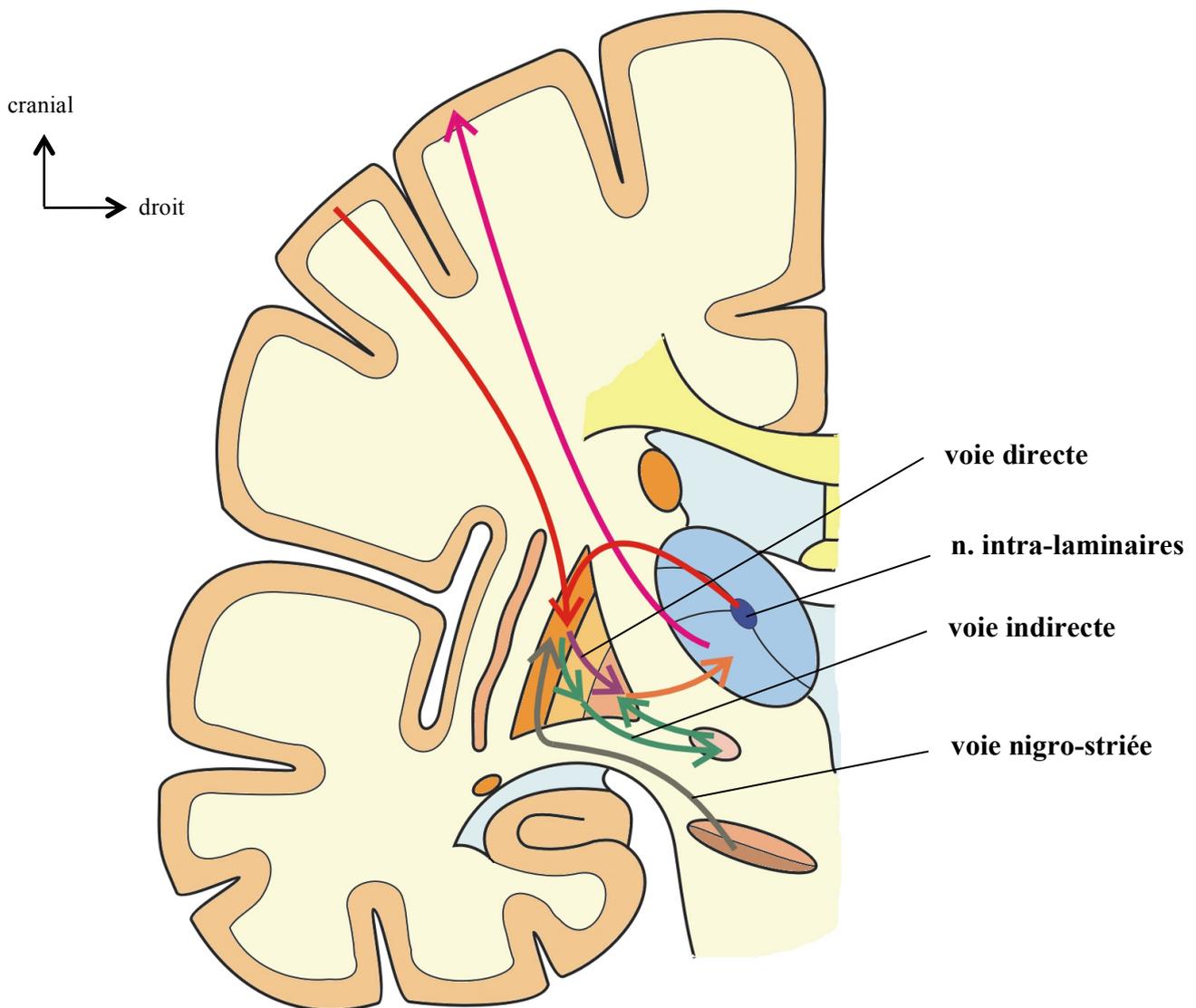

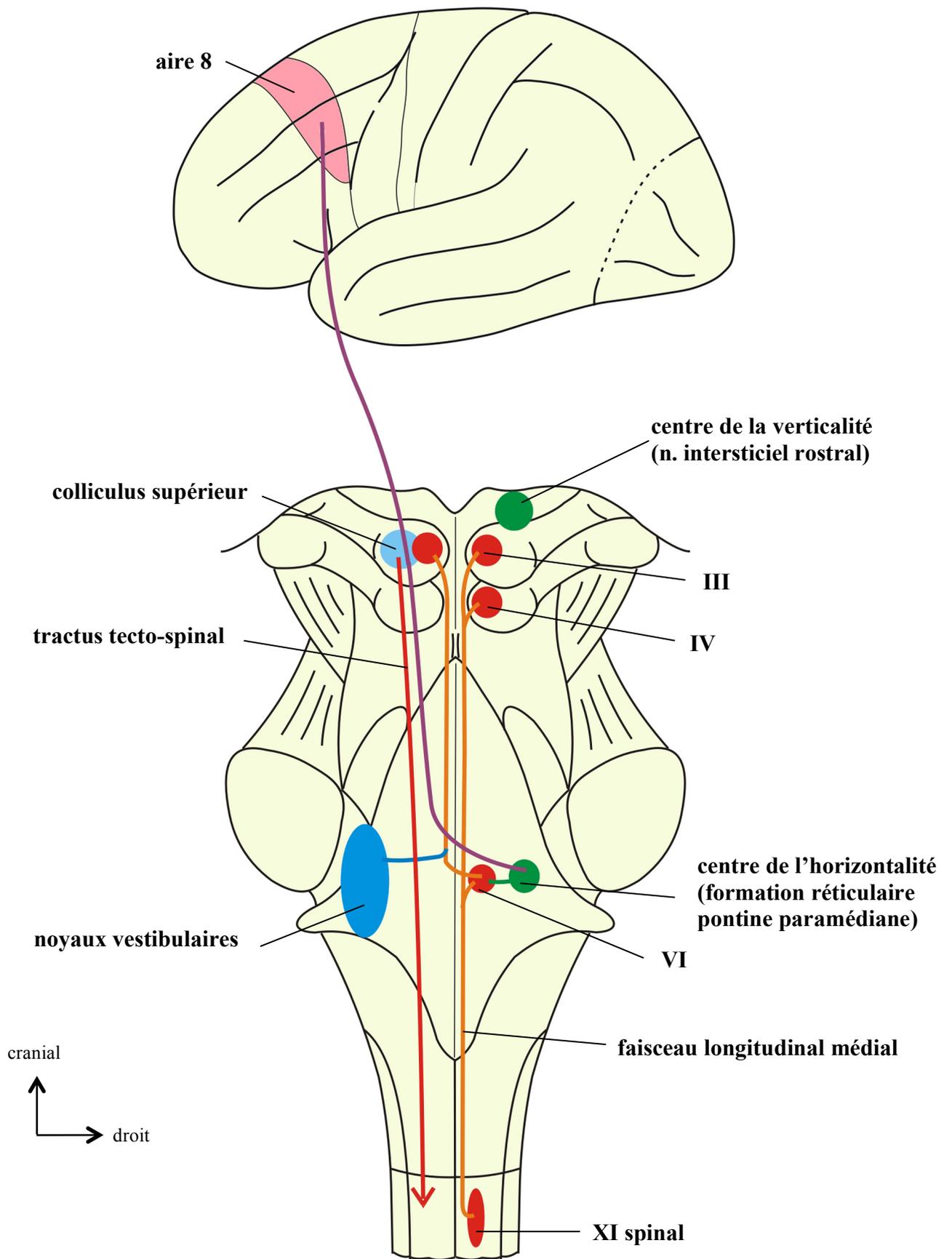

Voies de la motricité oculaire